



Original article

Comprehensive Clinicopathological Analysis of Oral Reactive Hyperplastic Lesions Diagnosed in Libyan Population: Cross-Sectional Multicentric Study

Ebtesam Aldieb^{1*}, Eman Aga¹, Yousef Hasen²¹Department of Oral Medicine, Oral Pathology, and Oral & Maxillofacial Surgery, Faculty of Dentistry, University of²Faculty of Dentistry, University of Zawia, Zawia, LibyaCorresponding Email: E.aldieb@uot.edu.ly

Abstract

Oral reactive hyperplastic lesions (ORHLs) are non-neoplastic tumor-like hyperplasia frequently developing in the oral mucosa due to chronic inflammation caused by many low-grade irritations. They are relatively common, and their clinical appearance resembles neoplastic proliferations. This study aims to determine the prevalence and distribution of ORHLs based on WHO's head and neck tumor classification (2022) in the Libyan population over the last 20 years and compare the results with previous literature. In this retrospective study, all the records of histologically diagnosed ORHLs between 2002 and 2023 collected from the Tripoli University Hospital and Saray Salam Center in Tripoli, Libya, were reviewed. Information regarding the age at diagnosis, gender, site affection, and histopathological diagnosis was extracted and analyzed using SPSS statistical software (V.26) using the Chi-square test. ORHLs constituted 14.5% of the total diagnosed cases (335/3210) in registered oral and maxillofacial biopsies. Pyogenic granuloma (PG) was the most common type of ORHL (48%) followed by irritational fibroma (IF) (30%), and peripheral giant cell granuloma (PGCG) (8%). The peak incidence of ORHLs was in the third and fourth decades (37.6% and 32.8% retrospectively), with an overall age at onset of diagnosis (Mean \pm SD 36.4 \pm 7). The relationship between the age categories and ORHLs was statistically significant ($P=0.03$). Female predominance was found in all lesions with a ratio (2:1). Gingiva was the most prevalent anatomical location for ORHLs, accounting for 31% of cases. There have been some similarities and inconsistencies between our findings and previous studies involving various populations. We found a clear geographic difference in the relative incidence of oral reactive lesions in each Libyan governorate. The occurrence of ORHLs in different nations can be retrospectively evaluated to improve knowledge of ORHLs, which is critical for pathologists and oral and maxillofacial surgeons.

Keywords. Epidemiology, Reactive Lesions, Oral Cavity, Prevalence, Clinicopathological Features, Histopathological Diagnosis.

Received: 16/11/24
Accepted: 07/01/25
Published: 12/01/25

Copyright © Khalij-Libya Journal (KJDMR) 2025. Open Access. Some rights reserved. This work is available under the CC BY-NC-SA 3.0 IGO license.

Introduction

Oral reactive hyperplastic lesions (ORHLs) may arise from persistent low-grade irritation that provokes an excessive tissue healing response. The soft tissue growth caused by this excessive reaction has similarities to a wide variety of pathologic lesions. Because the growth might be suggestive of a variety of normal anatomic structures, inflammation, cysts, abnormalities of development, and even neoplasms, this response presents a diagnostic challenge (1). ORHLs have a clinical appearance of growth of tissue with fibrous or flabby consistency, reddish hue, sessile in nature, or pedunculated, and can occur in several intraoral locations. Typically, the gingiva is the most susceptible to irritation caused by biofilm, calculus, food impaction, inadequately suited restorations or prosthesis, and iatrogenic causes. Patients may report no symptoms, or symptoms ranging from mild pain to bleeding. Radiographic signs are typically absent; however, in rare cases of severe lesions, localized alveolar bone resorption may be observed (2).

Histopathologically, ORHLs have been categorized by several researchers as giant cell types, fibrous, vascular, or hemorrhagic (3, 4), and others suggest that at various developmental stages, all of these entities constitute the same lesion (5, 6). Currently, According to WHO's head and neck tumor classification (2022) and the novel classification system introduced by a study performed by Fathy et.al 2024 (7), this system took into consideration the clinical appearance of the lesions in the oral cavity as well as their characteristic histopathological features. The clinical pictures comprised 4 groups, mucosal colored swellings, red to purple swellings, verrucous papillary swellings, and ulcerative lesions. On the other hand, the histopathological features were based on the nature of the tissue showing the hyperplastic changes whether involving both epithelium and connective tissue which include Pyogenic Granuloma (PG), Peripheral Giant Cell Granuloma (PGCG), Peripheral Ossifying Fibroma (POF), Focal Fibrous Hyperplasia (FFH), Palatal papillomatosis (PP) and Irritation Fibroma (IF), while lesions involving epithelium only including Squamous



Cell Papilloma (SCP) and Verruca Vulgarise (VV), finally, lesions involving connective tissue only include Traumatic Neuroma (TN) and Traumatic eosinophilic ulcer (TEU) (7).

Few epidemiology studies have assessed the prevalence of reactive lesions worldwide, even though they are the most common type of oral mucosal lesions. Evaluating the prevalence of these lesions is crucial for raising practitioner awareness and allocating healthcare resources as effectively as possible (2). Early management and timely diagnosis depend on understanding the distribution of various ORHLs (8). Additionally, histopathological findings are crucial for accurate diagnosis and effective treatment planning to prevent recurrence (9). A tissue biopsy determines the definitive diagnosis of oral lesions based on certain histological characteristics. A tissue specimens can confirm or rule out clinical diagnosis, and aid in diagnostic and treatment options. Furthermore, biopsy findings have unassailable legal medical value. (10, 11). The American Academy of Oral and Maxillofacial Pathology (AAOMP) considers biopsy to be the gold standard diagnostic method, which ordinary dentists can do (12).

To the best of our knowledge, no comprehensive study has been conducted on the distribution and frequency of ORHLs in Libya. As a result, the current study aims to use the most recent classification of head and neck tumors (2022) to assess the prevalence and distribution of each type of reactive lesion of the oral cavity in a Libyan population over an extended period covering two decades and to compare the results with the previous studies. Demographic data, incidence, and histological characteristics of lesions can assist practitioners in making more accurate differential diagnoses and managing patients more efficiently.

Methods

Ethical Statement

This study was approved by the Scientific Research and Ethics Committee at the University of Tripoli, Tripoli, Libya, and then by the head of each center. It conformed to the World Medical Association Helsinki Declaration's procedures for human beings, revised in 2013.

Study Design

The study was conducted using a cross-sectional retrospective design in a multi-center setting, adhering to the Strengthening the Reporting of Observational Studies in Epidemiology (STROBE) guidelines for reporting observational studies (9).

Patient cohort and data Collection

All patient case records of orofacial specimen biopsies documented in the database of the Department of Anatomical Pathology at Tripoli University Centre, Tripoli, Libya, were retrieved for the duration from January 2002 to December 2023, exceeding 20 years, as well as from the database of Saray Salam Center, Tripoli, Libya, covering the period from May 2021 to December 2023. Two oral pathologists have reviewed reports for cases of oral cavity ORHLs.

Inclusion and exclusion criteria

Reports with available Hematoxylin and Eosin-stained slides that were reinvestigated by two Oral Pathologists and then classified as reactive hyperplastic lesions were included in this study. Patients from all genders and ages who had sufficient clinical data were included. The study removed reports with incomplete or ambiguous diagnoses and duplicate cases. These criteria were used to improve the precision of the research being conducted.

Clinicopathological data

Clinical data, including age, gender, size, anatomical location, and clinical appearance of the lesion (color, shape, surface, and consistency) was obtained from patient files. The sites involved were the lips, palate, tongue, buccal mucosa, and gingiva. It was determined that the histopathological characteristics were determined by the nature of the tissue that had hyperplastic changes. These changes could involve the epithelial and connective tissue components, which are grouped into: epithelium hyperplasia only, connective tissue component hyperplasia, and both epithelial and connective tissue hyperplasia (Fig, 1).

Statistical analysis

All data were subjected to statistical analyses using SPSS software version 26.0® (IBM Corporation, New York, USA). Descriptive statistics were used to display percentages and frequencies of categorical variables, while continuous variables were expressed as mean \pm standard deviation (SD) or median range (in not normally distributed data). Pearson's Chi-squared test was used to determine the association between the categorical variables. $P < 0.05$ was considered statistically significant.

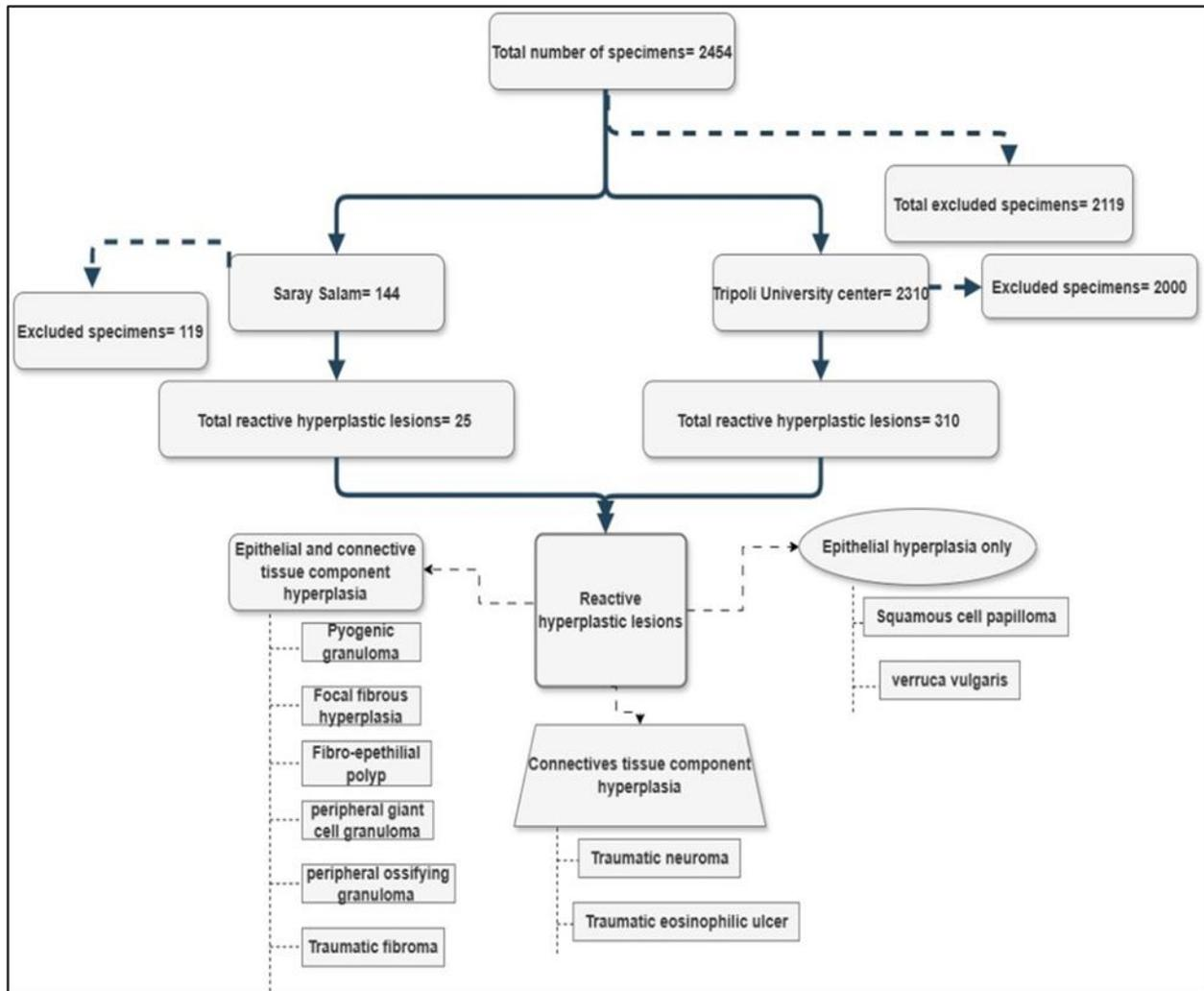

Figure 1: Screening process for the identification of Oral Reactive Hyperplastic Lesions

Results

Demographic and Clinicopathological Features of ORHLs

The comprehensive clinicopathological and demographic data are summarized in (Table 1). Total cases of 2310 specimens of orofacial lesions were examined by the Department of Anatomical Pathology at Tripoli University Hospital and Saray Salam Center, Tripoli, Libya, with 335 cases in which histological diagnoses were identified as ORHLs, resulting in a prevalence presented by (14.5%). Demographic analysis showed that ORHLs had females preferred, accounting for nearly two-thirds (63.0%) of all cases, compared to males at (37.0%), with a female to male ratio (F: M) 2: 1. The patient age at the diagnosis was ranged from 3 to 95 years, with an overall age (Mean \pm SD 36.4 \pm 7 and a Median age of 33 years), with the highest frequency observed in the age group (20-35), (37.6%). On the other hand, the middle age groups (13-19) are less frequently affected (8.4%), as illustrated in (Fig, 2).

On the other hand, our findings showed that the hyperplastic changes that occurred in the subgroup of epithelial and connective tissue components constituted the largest and most common category, making up 311 (92.8%) of the total cases, then followed by a group of epithelial hyperplasia only, accounting for 21 (6.26%), and a type that is less frequently occurring is the connective tissue component hyperplasia group, comprising 3 (0.9) of cases, as illustrated in (Fig, 3).

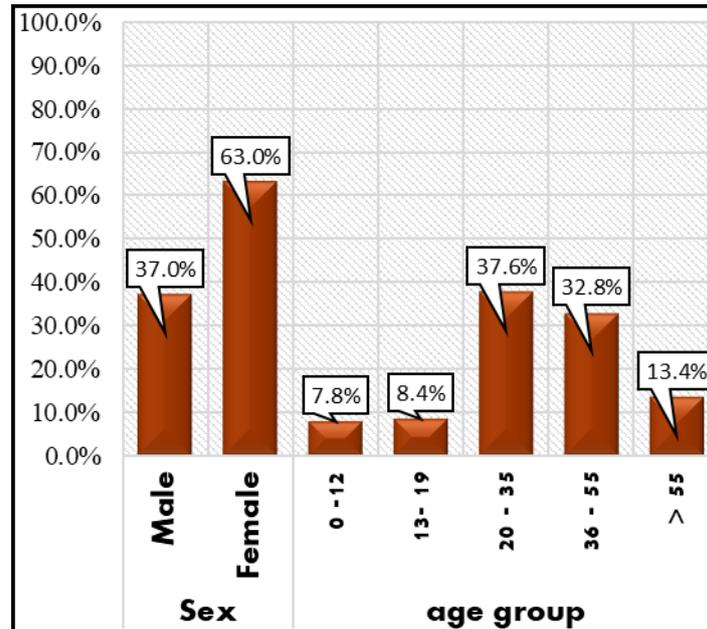

Figure 2. Distribution of Oral Reactive Hyperplastic Lesion by Sex and Age Groups

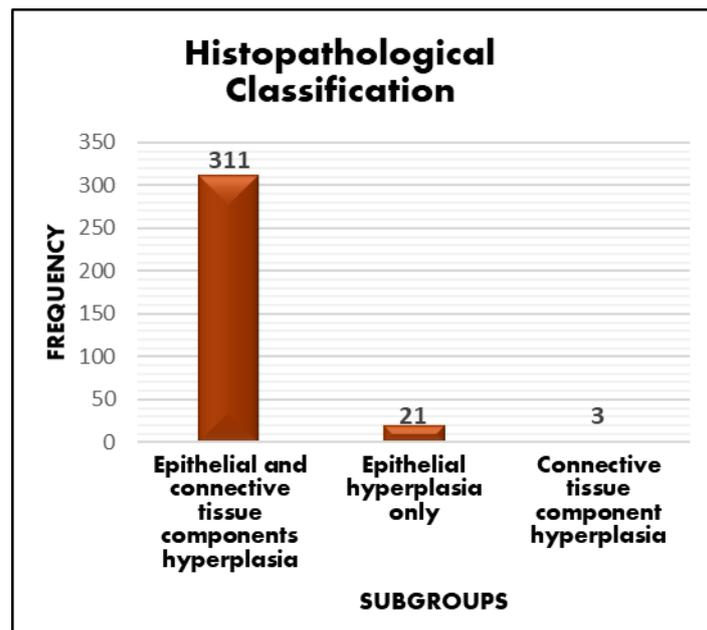

Figure 3. Histopathological classification of Oral Reactive Hyperplastic Lesions

Table 1. Summary of Demographic and Clinicopathological Features of ORHLs

Parameters		Frequency (N)	Percentage (%)
Age in years	Mean ± SD	36±17	
	Range	(3-95)	
Age group category	0-12	26	7.8
	13-19	28	8.4
	20-35	126	37.6
	36-55	110	32.8
	> 55	45	13.4
Gender	Female	211	63.0
	Male	124	37.0

Anatomical Site	Gingiva	91	31.2
	Tongue	77	26.4
	Buccal mucosa	52	17.8
	Lower lip	41	14.0
	Upper lip	7	2.40
	Palate	15	5.15
	Alveolar ridge	8	2.74
	Gross size, cm	Mean (SD)	1.2 (2)
Range		(0.5-6)	
Color	White to gray swelling	203	60.6
	Mucosal colored swelling	103	30.7
	Red to purple swelling	29	8.7
Histopathological Classification	Epithelial and connective tissue components hyperplasia	311	92.8
	Epithelial hyperplasia only	21	6.3
	Connective tissue component hyperplasia	3	0.9

Relative Frequency of ORHLs by Histopathological Diagnosis (Final Diagnosis)

The Histopathological diagnosis analysis revealed that PG was the most predominant form of ORHL, making up 161 cases (48.1% of the sample). The next most common form was IF, which accounted for 102 cases (30.4%). Then comes PGCG, which comprised 27 cases, or 8.1% of the overall. SCP was found in 18 cases (5.4%). Followed by POF was observed in 11 patients, accounting for 3.3% of all cases and FFH was found in nine cases, or 2.7%. VV appeared in four cases, accounting for (1.2%) of the total cases investigated. TN and TEU were the least common diagnoses, with only two cases (0.6%) of TN and one case of TEU (0.3) shown in (Fig, 4).

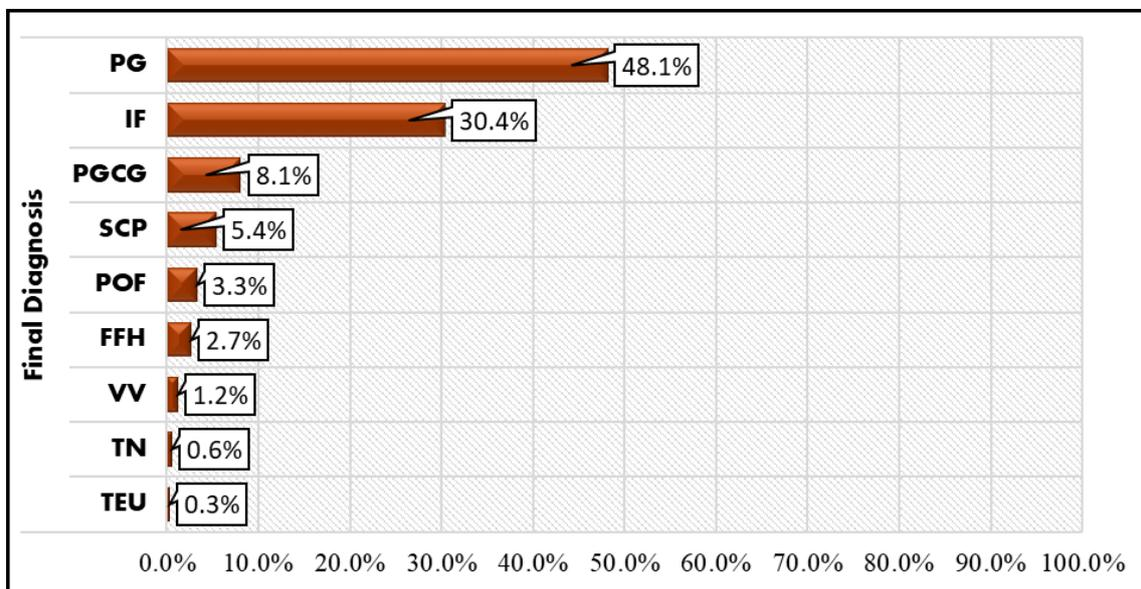

Figure 4. Distribution of ORHLs by histopathological diagnosis.

PG: Pyogenic granuloma, PGCG: Peripheral giant cell granuloma, POF: Peripheral ossifying fibroma, IF: Irritation fibroma, FFH: Focal fibrous hyperplasia, TN: Traumatic neuroma, VV: Verrucous vulgaris, SCP: Squamous cell papilloma, and TEU: Traumatic eosinophilic ulcer

Trends in Histopathological Classification of Diagnosed Cases from 2002 to 2023

The annual analysis showed that the number of cases of epithelial hyperplasia varied over the years, with a noticeable case gap from 2010 to 2021. Connective tissue component hyperplasia: Very few cases were noted, with none reported after 2010. Epithelial and connective tissue component hyperplasia: This category was the most frequently observed, peaking in 2006 and 2008. The incidence remained relatively high throughout the study period, with specific trends in a significant rise in 2023 (Fig. 5).

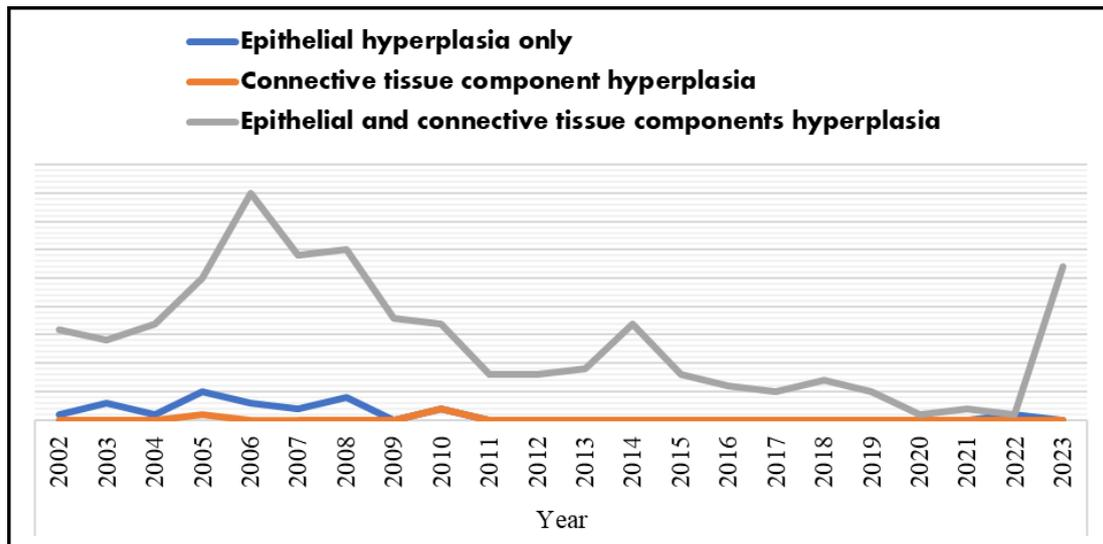

Figure 5. Trends in Histopathological Characteristics of Cases from 2002 to 2023

Analysis of ORHLs according to Sex and Age Group Categories

The distribution of ORHLs according to the patient's sex and age group has been presented in (Table 2) which revealed variety in results: PG is more common in females (31.6%) than in males (16.4%), with the largest frequencies identified in the age groups 20-35 and 36-55 (19.7% and 13.1%, respectively). The IF was virtually evenly distributed in two age groups: 20-35 and 36-55 years, with proportions of 11.3% and 11.9%, respectively, and it was more frequent in females (14.3%) than males (10.1%). In addition, PGCG commonly occurred in females (4.8%), while those aged 36 to 55 were more likely to have it (3.0%). The frequency of SCP was two times higher in females (3.6%) than males (1.8%) and the group aged 20 to 35 had the most common proportion (2.4%). However, POF was more frequent in females (0.9%) and had an elevated incidence in the 20-35 and 36-55 age groups with the same proportion (1.2%). FFH was greater in females (2.1%) and had a higher incidence in the age group 36-55 (1.5%). In contrast, VV and TN were all cases that affected males only (1.4% and 0.6% retrospectively), and the age group 20 to 35 was the more common category for them with the same percentage (0.2%). TEU was the latest form of lesions with only one case occurring in females (0.3%) and in the age group above 55 (0.3%). The Pearson Chi-square test indicated no statistically significant sex-based differences ($\chi^2 = 14.44$; $P = 0.150$) but revealed statistically significant age-related variations in case distribution ($\chi^2 = 48.60$; $P = 0.03$) (Table 2).

Table 2. Distribution of ORHLs by sex and age groups

*ORHL	Total N (%)	Sex		Age group (years)				
		Male	Female	3-12	13-19	20-35	36-55	>55
		N (%)	N (%)	N (%)	N (%)	N (%)	N (%)	N (%)
PG	161 (48.1)	55 (16.4)	106 (31.6)	15 (4.5)	20 (6.0)	66 (19.7)	44 (13.1)	16 (4.8)
IF	102 (30.4)	41 (12.2)	61 (18.2)	2 (0.6)	6 (1.8)	38 (11.3)	40 (11.9)	16 (4.7)
PGCG	27(8.1)	11 (3.5)	16(4.8)	6(1.8)	0(0.0)	6(1.8)	10(3.0)	10 (21.7)
SCP	18 (5.4)	6 (1.8)	12 (3.6)	2 (0.6)	0 (0.0)	8 (2.4)	6 (1.8)	2 (0.6)
POF	11 (3.3)	3 (0.9)	8 (2.4)	0 (0.0)	2 (0.6)	4 (1.2)	4 (1.2)	1 (0.3)
FFH	9 (2.7)	2 (0.6)	7 (2.1)	1 (0.3)	0 (0.0)	0 (0.0)	5 (1.5)	3 (0.9)
VV	4 (1.2)	4 (1.2)	0 (0.0)	0 (0.0)	0 (0.0)	2 (0.6)	1 (0.3)	1 (0.3)
TN	2 (0.6)	2 (0.6)	0 (0.0)	0 (0.0)	0 (0.0)	2 (0.6)	0 (0.0)	0 (0.0)
TEU	1 (0.3)	0 (0.0)	1 (0.3)	0 (0.0)	0 (0.0)	0 (0.0)	0 (0.0)	1 (0.3)
**P- value of sex = 0.15				**P- value of age = 0.03				

*ORHL: Oral reactive hyperplastic lesions, PG: Pyogenic granuloma, PGCG: Peripheral giant cell granuloma, POF: Peripheral ossifying fibroma, IF: Irritation fibroma, FFH: Focal fibrous hyperplasia, TN: Traumatic neuroma, VV: Verrucous vulgaris, SCP: Squamous cell papilloma, and TEU: Traumatic eosinophilic ulcer
 ** Pearson Chi-square

Analysis of ORHLs according to Anatomical Sites

The occurrence of ORHLs across diverse anatomical regions was analyzed and presented in (Table 3), indicating substantial differences. For those cases with available information, the preferential anatomic location was the gingiva (31.2%) of cases, followed by the tongue (29.4%) and buccal mucosa (17.5%). The lower lip with a proportion of (14.0%) has a higher affection for ORHLs than the upper lip, found only in (2.4%). Additionally, the upper lip and alveolar ridge showed lower percentages of all lesions with the proportions approximately near the same (2.4% and 2.7%, retrospectively). On the other hand, the most commonly observed lesion type was PG, which accounted for 35.1% of cases in the gingiva. This site also exhibited a notable occurrence of POF, which constituted 81.8% of lesions identified in that region. Conversely, lesions such as IF were predominantly found in the buccal mucosa (40.2%) and tongue (28.0%). The lower and upper lips demonstrated a more diverse distribution of ORHL types, although with lower overall frequencies; PG and IF were the most prevalent in these sites. The palate exhibited the least prevalence of ORHLs, with minimal representation from PG and IF. Additionally, the alveolar ridge showed a low percentage of lesions, with PGCG, PG, and POF reported in the alveolar ridge. The Pearson Chi-Square test results indicate a significant association between histological diagnosis and anatomical site, with (P= 0.001), this suggests that the distribution of histological diagnoses varies significantly across different anatomical sites.

Table 3. Distribution of ORHLs by the anatomical site

*ORHL	Gingiva	Tongue	Buccal Mucosa	Lower Lip	Upper Lip	Palate	Alveolar Ridge	**P-Value
	N (%)	N (%)	N (%)	N (%)	N (%)	N (%)	N (%)	
PG	47 (35.1)	41 (30.6)	8 (6.0)	25 (18.7)	3 (2.2)	8 (6.0)	2 (1.5)	0.001
IF	15 (14.4)	26 (28.0)	42 (40.2)	13 (13.4)	1 (0.0)	5 (4.9)	0 (0.0)	
PGCG	13 (72.2)	0 (0.0)	0 (0.0)	0 (0.0)	0 (0.0)	0 (0.0)	4 (14.2)	
SCP	0 (0.0)	8 (61.5)	1 (7.7)	1 (7.7)	2 (15.4)	1 (7.7)	0 (0.0)	
POF	9 (81.8)	0 (0.0)	0 (0.0)	0 (0.0)	0 (0.0)	0 (0.0)	2 (18.1)	
FFH	5 (55.5)	0 (0.0)	0 (0.0)	0 (0.0)	0 (0.0)	0 (0.0)	0 (0.0)	
VV	0 (0.0)	0 (0.0)	0 (0.0)	2 (50.0)	1 (25.0)	0 (0.0)	0 (0.0)	
TN	2 (100)	0 (0.0)	0 (0.0)	0 (0.0)	0 (0.0)	0 (0.0)	0 (0.0)	
TEU	0 (0.0)	1 (100)	0 (0.0)	0 (0.0)	0 (0.0)	0 (0.0)	0 (0.0)	
Total (%)	91(31.2)	76(26.4)	51(17.8)	41(14.0)	7(2.4)	14(5.15)	8(2.74)	

*ORHL: Oral reactive hyperplastic lesions, PG: Pyogenic granuloma, PGCG: Peripheral giant cell granuloma, SCP: Squamous cell papilloma, POF: Peripheral ossifying fibroma, IF: irritational fibroma, FFH: Focal fibrous hyperplasia, TN: Traumatic neuroma, VV: Verrucous vulgaris, SCP: Squamous cell papilloma, and TEU: Traumatic eosinophilic ulcer ** Pearson Chi-square

Analysis of ORHLs according to Clinical Features

The detailed clinical features of ORHLs according to histopathological diagnosis were summarized in (Table 4) and (Fig. 6). Regarding surface texture, the distribution was as follows: smooth surface lesions were the most common at 44 % (125 cases), followed by irregular surface lesions at 40% (115 cases). Ulcerated surface lesions comprised 10% (27 cases), and papillary surface lesions were the least common at 6% (18 cases). Concerning consistency, soft lesions were most frequent at 56% (182 cases), second most common is firm lesions at 41% (133 cases), elastic lesions were less common at 2% (6 cases), and hard lesions were rare at 1.2% (4 cases). Based on the color of the lesion, red to purple swellings were predominant, constituting 44.1% (148 cases). Mucosal-colored swellings were present in 30.0% (100 cases), and white to gray swellings were the least common at 21.1% (71 cases). For lesion size, the majority were under 3 cm, accounting for 89.0% (298 cases). Lesions between 3 to 5 cm constituted 8.1% (27 cases), and those over 5 cm were the least common at 3.0% (10 cases). For lesion size, the majority were under 3 cm, accounting for 89.0% (298 cases). Lesions between 3 to 5 cm constituted 8.0% (27 cases), and those over 5 cm were the least common at 3.0% (10 cases) (Fig. 6). The Pearson Chi-Square test results for all clinical features indicate that statistically significant differences between histological diagnosis and clinical features were accounted as the following: the size ($\chi^2 = 55.72$, P-value=0.001), the color ($\chi^2 = 63.21$, P-value=0.04), the surface texture ($\chi^2 = 295.5$, P-value=0.001), and the consistency ($\chi^2 = 43.92$, P-value=0.002). This result suggests that the distribution of histological diagnoses varies significantly across clinical features as found in (Table 4).

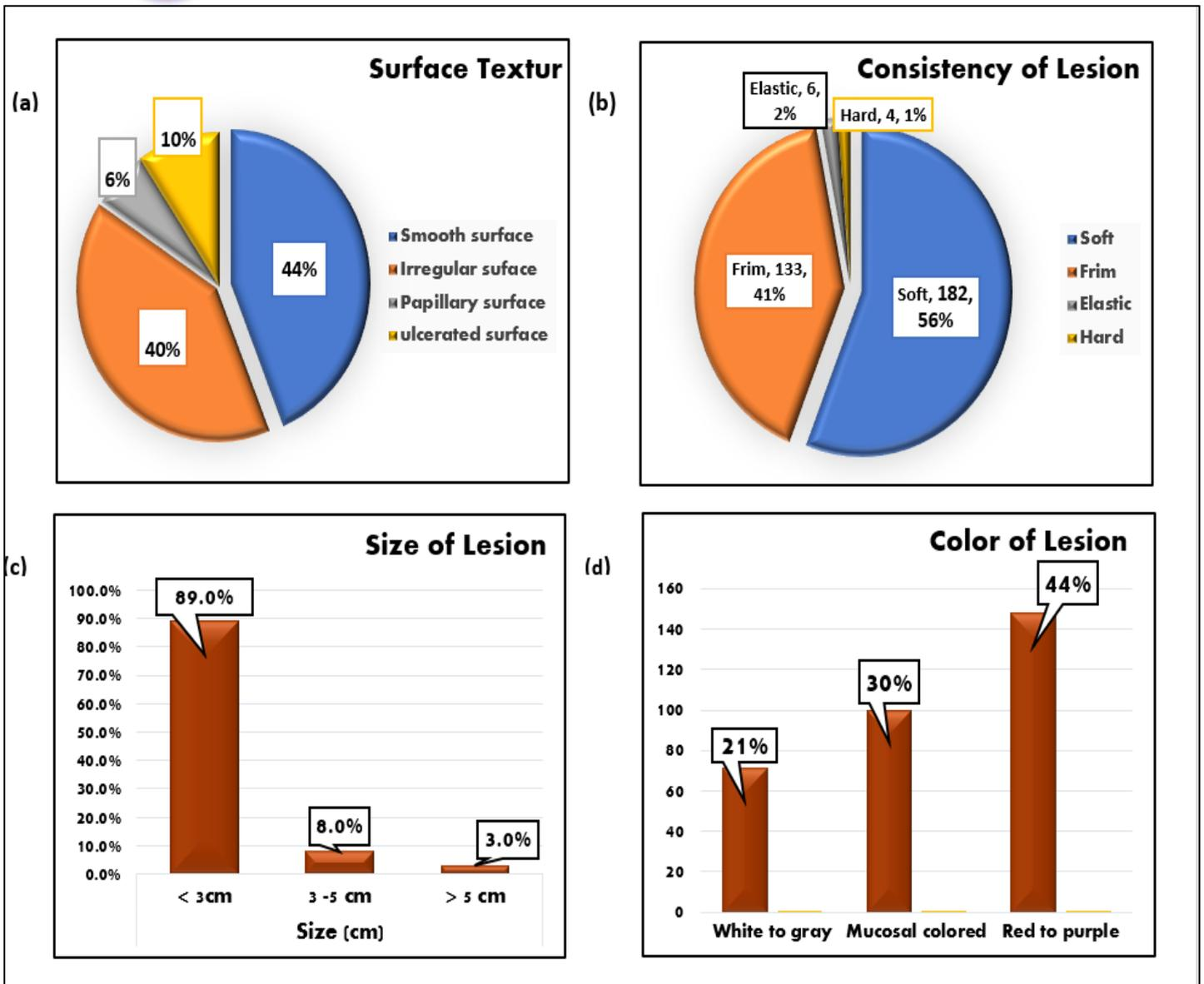

Figure 6: Distribution of Oral Reactive Lesions according to clinical features: a. Surface texture (smooth, irregular, papillary, or ulcerated surface), b. Consistency of lesion (soft, firm, elastic, or hard), c. Size of lesion (less than 3cm, 3-5, or more than 5cm. d. Color of lesion (white to gray, mucosal colored, or red to purple).

Table 4. Distribution of ORHLs according to Clinical Features

Parameter		Oral Reactive Hyperplastic Lesions N (%)								St. Test
		PG	IF	PGCG	POF	FFH	SCP	VV	TN	
Size (cm)	> 3	143 (52.7)	36 (10.8)	18 (5.4)	8 (2.4)	7 (2.1)	18 (5.4)	4 (1.2)	1 (0.30)	*P=0.001 **x ² =55.7
	3-5	13 (3.9)	10 (3)	8 (2.4)	0 (0.0)	1 (0.3)	0 (0.0)	0 (0.0)	1 (0.3)	
	<5	5 (1.5)	1 (0.3)	1 (0.3)	3 (0.9)	1 (0.3)	0 (0.0)	0 (0.0)	1 (0.30)	
Color	Mucosal Colored	48 (15.0)	32 (5)	8 (2.5)	2 (0.6)	5 (1.6)	3 (0.9)	1 (0.3)	1 (0.3)	*P=0.04 **x ² =63.2
	White to gray	33 (10.2)	1 (0.3)	7 (2.2)	9 (2.8)	4 (1.3)	13 (4.1)	3 (0.9)	1 (0.3)	
	Red to purple	84 (25.3)	54 (16.9)	10 (3.1)	0 (0.0)	0 (0.0)	0 (0.0)	0 (0.0)	0 (0.0)	
Surface Texture	Smooth	47 (16.5)	53 (18.6)	4 (1.4)	5 (1.8)	1 (0.4)	2 (0.7)	0 (0.0)	1 (0.4)	*P=0.001 **x ² =295.5

	Irregular	68 (23.9)	17 (6.0)	12 (4.2)	4 (1.4)	5 (1.8)	0 (0.0)	0 (0.0)	0 (0.00)	
	Papillary	0 (0.0)	0 (0.0)	0 (0.0)	0 (0.0)	0 (0.0)	14 (4.9)	4 (1.4)	0 (0.0)	
	Ulcerated	21 (7.4)	1 (0.40)	4 (1.4)	1 (0.4)	0 (0.0)	0 (0.0)	0 (0.0)	0 (0.0)	
Consistency	Soft	106 (32.7)	38 (11.7)	14 (4.3)	0 (0.0)	6 (1.8)	2 (0.6)	0 (0.0)	1 (0.3)	*P=0.002 *x²=43.9
	Firm	68 (20.9)	38 (11.7)	9 (2.8)	1 (0.3)	3 (0.9)	16 (4.9)	2 (0.6)	1 (0.3)	
	Elastic	1 (0.3)	2 (0.6)	2 (0.6)	0 (0.0)	0 (0.0)	0 (0.0)	0 (0.0)	0 (0.0)	
	Hard	2 (0.6)	2 (0.6)	0 (0.0)	10 (3.1)	0 (0.00)	0 (0.0)	0 (0.0)	0 (0.0)	

PG: Pyogenic granuloma, PGCG: Peripheral giant cell granuloma, POF: Peripheral ossifying fibroma, IF: irritational fibroma, FFH: Focal fibrous hyperplasia, TF: Traumatic fibroma, TN: Traumatic neuroma, VV: Verrucous vulgaris, SCP: Squamous cell papilloma. *P value ** Pearson Chi-square.

Analysis of ORHLs according to histopathological features

ORHLs were examined and analyzed based on their histopathological characteristics and detailed findings information can be found in (Table 5). The normal epithelial surface was a common comparison (56%) over half of the total cases of ORHLs (Fig, 7), especially in PG, which comprised 31% of the cases followed by IF in 14.9% of cases. Atrophic epithelium was rare across all lesion types (5%), while hyperplastic changes were less frequent in one-third of cases (32%). A strong association between epithelial surface features and lesion type is indicated by Pearson Chi-square ($\chi^2=71.4$, $P=0.001$). On the other hand, regarding the connective tissue component as shown in (Fig, 8), Inflammatory infiltration was the predominant feature found in (46%) of the total cases of the sample it was commonly present in PG (143 cases). Also, chronic inflammation was a dominant feature in PG and IF which was present in about (97 and 44 cases prospectively), while acute inflammation was less common (20.1% of PG lesions), However, the inflammation was a rare histological feature of VV which only accounted (for 0.3% of cases), and was absent on TN. The results demonstrated a significant statistical difference between inflammation and inflammation type and ORHLs ($\chi^2=75.5$, $P=0.001$, and $\chi^2=25.0$, $P=0.001$ retrospectively). Fibrous and blood vessel proliferation were notable, especially in PG (18.1% and 36.8% respectively). Mineralized tissue was common on POF and TF accounted similar proportion (1.6%) and was uncommon on the remaining types of ORHLs. However, the multinucleate giant cells were mainly found in PGCG comprised (7.6%). The Pearson Chi-Square test reported a statistically significant difference between the fibrous, blood vessel proliferation, and multinucleated cell features and various types of ORHLs as shown in (Table 7). Moreover, histopathologic images of some of these lesions were provided in (Fig, 9) for better understanding.

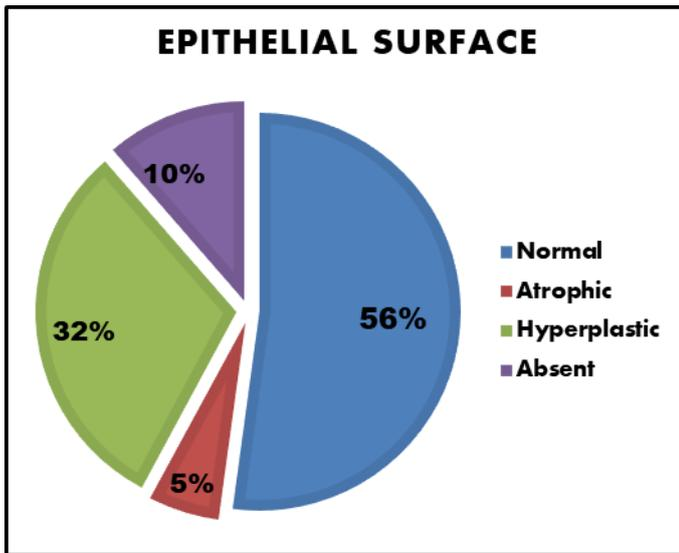

Figure 7: Distribution of the lesion according to histopathological features (epithelium surface)

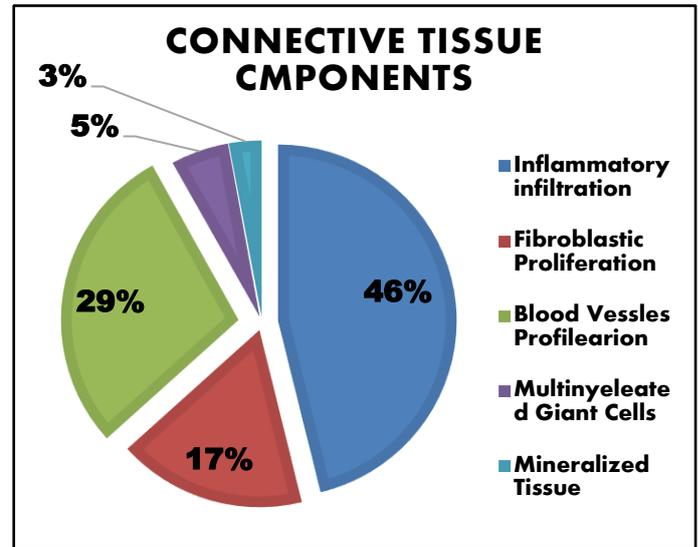

Figure 8: Distribution of the lesion according to histopathological features (Connective tissue components)

Table 5: Distribution of ORHLs according to Histopathological Features

Parameters	Oral Reactive Hyperplastic Lesions N (%)									
		PG	FFH	PGCG	POF	IF	SCP	VV	TN	St. Test
Epithelial	Normal	96 (31)	5 (1.6)	12 (3.9)	1 (0.3)	46 (14.9)	7 (2.3)	2 (0.6)	0 (0.0)	*P=0.001 **X2=71.4
	Atrophic	4 (1.3)	1 (0.3)	1 (0.3)	2 (0.6)	8 (2.6)	0 (0.0)	0 (0.0)	0 (0.0)	
	Hyperplastic	37 (12)	2 (0.6)	5 (1.6)	2 (0.6)	34 (11)	10 (3.2)	2 (0.6)	0 (0.0)	
	Absent	16 (5.2)	1 (0.3)	6 (1.9)	0 (0.0)	6 (1.9)	1 (0.3)	0 (0.0)	2 (0.6)	
Inflammation	Yas	143 (46.1)	8 (2.6)	15 (4.8)	4 (1.3)	47 (15.2)	10 (3.2)	1 (0.3)	0 (0.0)	*P=0.001 **X2=75.5
	NO	10 (3.2)	1 (0.3)	9 (2.9)	1 (0.3)	47 (15.2)	8 (2.6)	3 (1.0)	2 (0.6)	
Inflammation Type	Chronic	97 (42.4)	7 (3.1)	14 (6.1)	4 (1.7)	44 (19.2)	10 (4.4)	1 (0.4)	0 (0.0)	*P=0.001 **X2=25.0
	Acute	46 (20.1)	1 (0.4)	0 (0.0)	0 (0.0)	3 (1.3)	0 (0.0)	0 (0.0)	0 (0.0)	
Inflammatory Intense	Mild	104 (45.4)	5 (2.2)	12 (5.2)	1 (0.4)	37 (16.2)	9 (3.9)	1 (0.0)	1 (0.0)	*P=0.001 **X2=30.8
	Moderate	17 (7.4)	3 (1.3)	1 (0.4)	0 (0.0)	4 (1.7)	0 (0.0)	0 (0.0)	1 (0.4)	
	Intense	22 (9.6)	0 (0.0)	2 (0.9)	3 (1.3)	6 (2.6)	1 (0.4)	0 (0.0)	1 (0.0)	
Fibrous	Yas	56 (18.1)	0 (0.0)	10 (3.2)	3 (1.0)	14 (4.6)	2 (0.6)	0 (0.0)	0 (0.0)	*P=0.001 **X2=40.5



Proliferation	No	97 (31.3)	9 (2.9)	14 (4.5)	2 (0.6)	80 (25)	16 (5.2)	4 (1.3)	2 (0.6)	
Blood vessels Proliferation	Yas	114 (36.8)	4 (1.3)	7 (2.3)	0 (0.0)	15 (4.9)	2 (0.6)	0 (0.0)	0 (0.0)	*P=0.001 **X2=116
	No	39 (12.6)	5 (1.6)	17 (5.5)	5 (1.6)	79 (25.2)	16 (5.2)	4 (1.3)	2 (0.6)	
Mineralized Tissue	Yas	3 (1.0)	0 (0.0)	2 (0.6)	5 (1.6)	5 (1.6)	0 (0.0)	0 (0.0)	0 (0.0)	*P=0.001 **X2=71.8
	No	150 (48.4)	9 (2.9)	22 (7.1)	0 (0.0)	89 (28.7)	18 (5.8)	4 (1.3)	2 (0.6)	
Multinucleate Giant Cells	Yas	1 (0.3)	0 (0.0)	24 (7.6)	0 (0.0)	2 (0.3)	0 (0.0)	0 (0.0)	0 (0.0)	*P=0.001 **X2=259
	No	152 (49.0)	9 (2.4)	0 (0.0)	5 (1.6)	92 (29.7)	18 (5.8)	4 (1.3)	2 (0.6)	
Hemorrhage	Yas	2 (0.6)	0 (0.0)	2 (0.6)	0 (0.0)	2 (0.6)	0 (0.0)	0 (0.0)	0 (0.0)	*P=0.68 **X2=6.61
	No	151 (48.7)	9 (2.9)	22 (7.1)	5 (1.6)	92 (29.7)	18 (5.8)	4 (1.3)	2 (0.6)	

PG: Pyogenic granuloma, PGCG: Peripheral giant cell granuloma, POF: Peripheral ossifying fibroma, IF: irritational fibroma, FFH: Focal fibrous hyperplasia, TN: Traumatic neuroma, VV: Verrucous vulgaris, SCP: Squamous cell papilloma. *P value ** Pearson Chi-square.

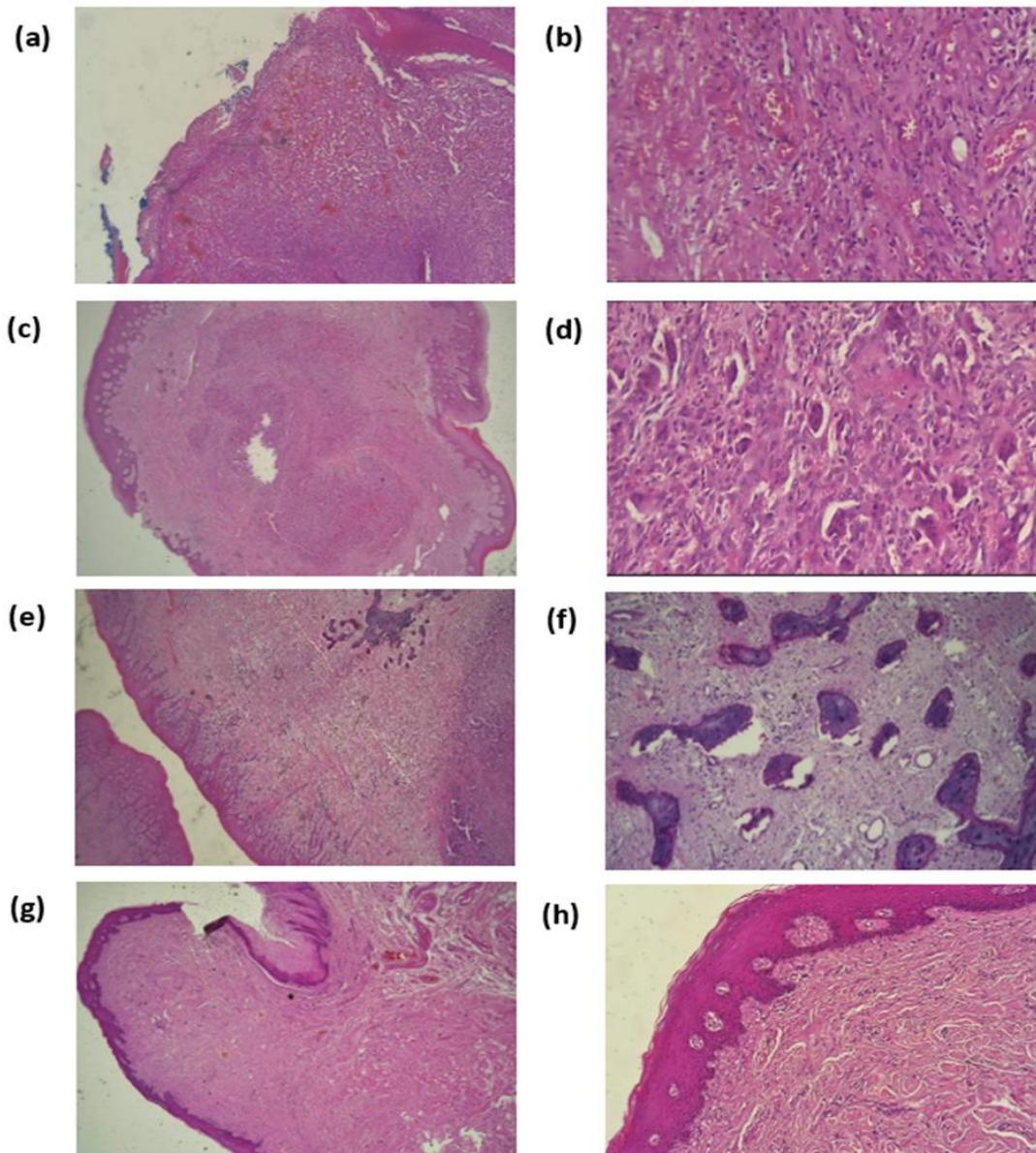

Figure 9. Representative Hematoxylin and eosin staining photomicrographs of histopathological features of ORHLs. (a) PG (40×) exhibits a lobated pattern the lesion is covered by an ulcerated thin layer of stratified squamous epithelium; (b) high magnification of the same case showing proliferation of endothelial cells and a large number of inflammatory cells (200×). (c) PGCG with thin and long epithelial projections (40×); (d) high magnification showed nodular prefiltration of multinucleated giant cells (200×). (e) POF with mineralized product in the connective tissue (40×); (f) high magnification of the same case demonstrating irregular bone trabeculae formed (200×); (h) IF showing hyperplastic epithelium with bundles of collagen fibers (40×); same case with high magnification showed connective tissue with chronic inflammatory cells (200×)

Discussion

A population-based prevalence or cross-sectional study is currently being conducted in Tripoli, Libya, to determine the frequency and clinicopathological features of ORHLs over 22 years. The current population sample is considered a suitable representation of the Libyan population in Tripoli, as the specimens were obtained from the Oral and Maxillofacial Department at Tripoli University Centre, one of Tripoli's largest and highly respected dental care hospitals. Additionally, every report specimen examined from the Saray Salam Center, Tripoli, Libya was included in the current study. Direct comparisons of histological diagnoses of lesions may be impossible due to heterogeneity in sample collection methods, patient age groups, and study design (13).



Out of a total of 2310 oral specimens, 14.5% had ORHLs. In agreement with our results, recent epidemiologic studies have revealed nearly similar to results conducted in Nigeria (14.2%) (14), Kuwait (13.9%) (15), and India (11.7%) (16). However, other studies conducted in different nations showed a higher incidence of ORHLs among oral lesions, Nepal (67.56%) (17), Iran (34.6%) (18), Egypt (33%) (7), and Brazil (22.25%) (2). On the other hand, a much lower prevalence approximates about half, and less of our prevalence observed in another research performed by Buchner et al., (6.7%) (19), Effiom et al., (5.6%) (20), and Motamedi et al., (5%) (21). Different terminology and classification systems may explain the difference in the frequency of reactive hyperplastic lesions among nations. In addition, differences in geography, lifestyle, race, study methodology, and sample size might have affected the results.

From point-of-year trend analysis, the current study's prevalence of ORHLs by year revealed a significant variability over two decays, it shows a marked decline in ORHLs incidence between 2018 and 2020, which coincided with the start of the COVID-19 pandemic, which led to the closure of multiple institutions and the concentration and guidance of hospitals and medical personnel toward combating Corona, this observation also demonstrated by research conducted recently on Egypt (22). However, the prevalence of ORHLs significantly increased between 2022 and 2023, which might require additional research into the factors causing the increase in demand.

As demonstrated by our study, which had a female predominance (63%), the literature suggests that ORHLs have a stronger impact on female patients than male patients. (6, 15, 23, 24). Males were more prevalent in some studies (3, 25). The literature confirms that hormone imbalance, stress, and chronic irritation all contribute to an elevated risk of ORHLs and that female patients are more likely to observe and share changes in their oral cavity. The female predilection also supports these findings.

The age of onset is crucial for making a differential diagnosis of a lesion. In our study, the overall mean age of patients with various forms of ORHLs was 36.4±7 years, consistent with results published from other countries (4, 26). In addition, in line with research from Nigeria (14), Saudi Arabia (23), Iran (18), and Portugal (27), the average age of ORHLs in our study was discovered to be between the second and fourth decades. This could arise as a result of the middle-aged population's frequent exposure to trauma, low-grade inflammatory stimuli, or recurring irritation, which are believed to be the main risk factors for the majority of ORHLs.

In this study, gingiva was found to be the most commonly affected site for ORHLs, accounting for 31% of cases. This finding aligns with the results reported by Dutra et al., (2) and Nair et al., (28). In the same manner, Kadeh et al. (26) and Hunasgi et al. (29) suggested that the gingiva's frequent involvement may be due to its increased exposure to various irritants. Notably, our result found that PGCG and POF were exclusively localized to the gingiva or alveolar mucosa. This specific distribution is likely attributed to their origin from the periosteum or periodontal ligament which contains cells capable of generating bone and cementum, as Shadman et al. (30) and Wu et al. (31) proposed. This observation is further corroborated by several other studies, including those conducted by Ghandi et al., (32), Patil et al., (33), and more recently, Fligelstone and Ashworth (34).

The current study showed that PG was the most common prevalence lesion comprising (48.1%) of all ORHLs, consistent with the findings of other studies conducted on the issue (35-37). Whereas PG had the second most common type of ORHLs in previously reported researches (18, 23, 38). Our research revealed that the highest age of PG incidence occurred between the second and fourth decades of life, these observations support studies by (25, 39). It should be highlighted that in most of the studies, including ours, PG was more frequent in females (31.6%) (15, 17, 38, 40). Despite this, several authors noted a preference for men. (41, 42). Mishra and Pandey (43) demonstrated that gender prediction is not specified. Consistent with other studies, PG could be related to hormonal changes, specifically, to the vascular effects of female hormones. Furthermore, the gingiva was found to be the most common site for PG, which aligns with the results reported by several researchers, including Metwall et al., (22) Dutra et al., (2) Dakkam et al., (38) Amirchaghmaghi et al., (25), and Naderi et al. (3). The predominant color observed among the lesions was reddish, accounting for (25.0%) of cases. This characteristic reddish appearance can be attributed to the typical histological structure of PG, which consists of highly vascularized granulation tissue containing numerous blood vessels.

Interestingly, IF was considered the second most prevalent lesion in our study with 102 cases (30.4%), this result is consistent and agrees with the findings in a few studies (26, 44). On the contrary, most of the prior studies have disagreed with our result, they reported that PG was the most prevalent lesion followed by IF, and they reported various prevalences at 57.4% (Reddy et al., 2012) (42), 69.3% (Vidyanath et al., 2015) (45), 37.4% (Sangle et al., 2018) (46), 72.09% (Dutra et al., 2019) (2), and 61% (Zhao et al., 2023) (47). This result can be explained by the fact that irritational fibroma has many terminologies utilized to describe these

lesions in the literature, including traumatic fibroma, fibroepithelial polyp, and inflammatory fibrous hyperplasia.

Regarding gender, IF occurs most frequently in females (18.2%) in accordance with the results of previous studies (15, 17, 38, 40). Despite this, a few authors observed a preference for males (3, 39, 44). Additionally, in agreement with findings from previous studies, our research showed that a high incidence of IF occurred between the third and fourth decades, with in agreement findings of researches (29, 38). However, other studies revealed that IF was more common in the elderly after the fourth decade of life (14, 23). Differences in oral health and the frequency and length of exposure to different kinds of irritation could explain the age disparity in IF between countries. Moreover, the location with the greatest prevalence was buccal mucosa (40.2%), followed by the tongue (28%), which is consistent with previous research (43, 48). According to Soyele et al. (14), Lakkam et al. (38), and Dutra et al. (2), the gingiva is the most commonly affected site.

In this current research, clinical features of ORHLs show remarkable variety; among the lesions evaluated, those shorter than 3 cm were much more common, accounting for 89.0% of cases. This result is consistent with several other global studies (49, 50), current research suggesting larger lesions could indicate a more severe or expanded reactive response, indicated by a statistically significant difference in size categories ($P=0.001$). The majority of ORHLs had smooth surfaces, comprising 125 cases (44%), followed by irregular surfaced lesions with 115 cases (40%) and ulcerated surface lesions with 27 cases (10%), and the least common was papillary surface only (6%). These findings were consistent with those shown by Kazmi et al, (51). Furthermore, many cases found with IF (53, 18.6%) and PG (47, 16.5%) exhibited smooth surfaces. The color of the lesion is another important factor, with red to purple lesions being the most commonly observed (44.1%), among these lesions, the majority of cases with PG (48, 15%) exhibited red color. This finding was comparable to that demonstrated by studies (44, 52). Where mucosal-colored lesions accounted for 30%, with statistical significance ($P=0.04$). This suggests that coloration may represent underlying vascular or inflammatory concerns pertinent to the clinical assessment of ORHL.

The current study found a high incidence of histological characteristics specific to each condition, including vascular growth in PG, mineralized material in POF, and multinucleated giant cells in PGCL. These characteristics were also observed in other groups' lesions, indicating some overlap in histological diagnostic criteria. This could explain the observed frequency disparities in the literature and support the theory that these diseases are caused by distinct tissue reactivity to similar trigger factors (53).

Surprisingly, the histological findings of ORHLs in this study provide useful information on their etiology. Our analysis revealed that almost all (92.8%) of the cases observed during the experimental period were characterized by hyperplasia of both epithelial and connective tissue components, which is commonly associated with chronic low-grade trauma. This finding is consistent with recent research conducted by Fathy et al 2024., (1). This finding explains why these etiological elements dominate the microscopic features of the lesions. Furthermore, the histological appearance corresponds to the nature of the stimuli, implying a reactive proliferation in response to chronic, low-grade irritation.

In contrast, all cases of ORHLs classified as epithelial hyperplasia are caused by the human papillomavirus (HPV). Successful HPV infection begins with entry and replication in stratified squamous epithelial cells, followed by differentiation, which results in epithelial hyperplasia alterations (Shafti-Keramat et al., (54); Rautava and Syrjänen, (55). In the current study, HPV-induced lesions (verruca vulgaris, Heck's disease, and condyloma acuminatum) accounted for fewer than 1% of the observed cases, indicating a restricted spread of the infection in the Libyan community.

Lastly, the reactive lesions in the category of connective tissue hyperplasia in this study comprised (0.9%) which is a significantly lower prevalence proportion such in TN (0.6%) and TEU (0.3%), these prevalences were consistent with results reported by a study done on the Egyptian population (22) where the prevalence was observed to be TEU (0.7%) and TN (0.2%).

Implications for practice

The statistical analysis in the current study confirmed strong associations between lesion types and their features, highlighting the importance of these findings for accurate diagnosis and treatment. Overall, the study enhances the understanding of lesion classification in clinical practice.

Limitations of the study

The current study had some limitations. One limitation is that the data was a retrospective study, and the records used were not created specifically for our research, which may impact the retrieved data quality. Another limitation is that there was not enough clinical data to identify the etiological factors related to the development of ORHLs. However, the present research was the first to analyze the frequency and pathology of biopsied reactive lesions of the oral cavity in a Libyan population.



Recommendation

Based on the study's findings, several recommendations are made. Through educational programs, enhance awareness among healthcare providers about the higher incidence of oral reactive hyperplastic lesions in females and specific age groups. Implement regular oral health screenings, especially for individuals aged 20-35 and 36-55 years, to enable early detection and treatment. Conduct further research to explore genetic, hormonal, and environmental factors contributing to the higher incidence in these groups. Develop standardized diagnostic and treatment protocols to ensure consistent patient care. Educate patients on the importance of good oral hygiene and seeking prompt medical attention for oral lesions, providing information on common lesion types and their clinical features for early identification.

Conclusion

The study found that 14.5% of patients had ORHLs, with PG being the most common. The gingiva was the most common site of involvement, followed by the tongue. The study found a significant correlation between oral ORHLs and their histological categories. The shared characteristics may indicate distinct stages of the same traumatic/inflammatory etiology. Familiarity with common oral lesions helps with clinical diagnosis and differential diagnosis, allowing for accurate patient evaluation and management. Early detection and surgical excision can reduce complications. The study's variance in reactive lesions may be due to cultural differences and study design aspects, which require further research.

Acknowledgments

The authors are grateful for the support of the Department of Anatomical Pathology at Tripoli University Hospital and Saray Salam Center in Tripoli, Libya. Special thanks are extended to Dr. Hana Mohammed Wall for her assistance in data collection and for Dr. Arabia Haberb Hiba, for taking photomicrographs.

Conflict of Interest

There are no financial, personal, or professional conflicts of interest to declare.

Data availability statement

The data that support the findings of this study are available on request from the corresponding author. The data are not publicly available due to privacy or ethical restrictions.

Conflict of interest. Nil

References

1. Esmeili, T., F. Lozada-Nur, and J. Epstein, Common benign oral soft tissue masses. *Dent Clin North Am*, 2005. 49(1): p. 223-40, x.
2. Dutra, K.L., et al., Incidence of reactive hyperplastic lesions in the oral cavity: a 10-year retrospective study in Santa Catarina, Brazil. *Braz J Otorhinolaryngol*, 2019. 85(4): p. 399-407.
3. Naderi, N.J., N. Eshghyar, and H. Esfehian, Reactive lesions of the oral cavity: A retrospective study on 2068 cases. *Dent Res J (Isfahan)*, 2012. 9(3): p. 251-5.
4. Kfir, Y., A. Buchner, and L.S. Hansen, Reactive lesions of the gingiva. A clinicopathological study of 741 cases. *J Periodontol*, 1980. 51(11): p. 655-61.
5. Ramu, S. and C. Rodrigues, Reactive hyperplastic lesions of the gingiva: a retrospective study of 260 cases. *World J Dent*, 2012. 3(2): p. 126-30.
6. Vidyanath, S., et al., Reactive hyperplastic lesions of the oral cavity: A survey of 295 cases at a Tertiary Health Institution in Kerala. *J Oral Maxillofac Pathol*, 2015. 19(3): p. 330-4.
7. Fathy, S., et al., Oral Reactive Hyperplastic Lesions: Prevalence in Egypt and Proposal of Novel Classification System. 2024.
8. Montazer Lotf-Elahi, M.S., G. Farzinnia, and Z. Jaafari-Ashkavandi, Clinicopathological study of 1000 biopsied gingival lesions among dental outpatients: a 22-year retrospective study. *BMC Oral Health*, 2022. 22(1): p. 154.
9. Mohammad, S., M. Khan, and A. ur Rehman, A clinicopathological study of the reactive hyperplastic lesions of oral mucosa. *Pakistan Oral & Dental Journal*, 2020. 40(3): p. 159-161.
10. Mota-Ramírez, A., F.J. Silvestre, and J.M. Simó, Oral biopsy in dental practice. *Med Oral Patol Oral Cir Bucal*, 2007. 12(7): p. E504-10.
11. Almoznino, G., et al., Oral and maxillofacial pathologies in young-and middle-aged adults. *Oral diseases*, 2015. 21(4): p. 493-500.
12. Melrose, R.J., et al., The use of biopsy in dental practice. The position of the American Academy of Oral and Maxillofacial Pathology. *Gen Dent*, 2007. 55(5): p. 457-61; quiz 462-3, 488.
13. Goutzanis, L., Differential Retrospective Analysis in Oral Cancerous, Pre-cancerous, and Benign Tissue Biopsies. *Cureus*, 2022. 14(5): p. e24956.



14. Soyele, O.O., et al., Pattern of distribution of reactive localised hyperplasia of the oral cavity in patients at a tertiary health institution in Nigeria. *Afr Health Sci*, 2019. 19(1): p. 1687-1694.
15. Joseph, B.K., et al., Analysis of oral and maxillofacial pathology lesions over an 18-year period diagnosed at Kuwait University. *J Investig Clin Dent*, 2019. 10(4): p. e12432.
16. Sangle, V.A., et al., Reactive hyperplastic lesions of the oral cavity: A retrospective survey study and literature review. *Indian Journal of Dental Research*, 2018. 29(1): p. 61-66.
17. Poudel, P., et al., Clinicopathological Analysis of Oral Lesions - A hospital based retrospective study. *Kathmandu Univ Med J (KUMJ)*, 2019. 17(68): p. 311-315.
18. Kalantari, M. and A. Alavi Samani, A Survey of Oral and Maxillofacial Biopsies Over a 23-year Period in the Southeast of Iran. *J Dent (Shiraz)*, 2022. 23(3): p. 298-306.
19. Buchner, A., A. Shnaiderman-Shapiro, and M. Vered, Relative frequency of localized reactive hyperplastic lesions of the gingiva: a retrospective study of 1675 cases from Israel. *J Oral Pathol Med*, 2010. 39(8): p. 631-8.
20. Effiom, O.A., W.L. Adeyemo, and O.O. Soyele, Focal Reactive lesions of the Gingiva: An Analysis of 314 cases at a tertiary Health Institution in Nigeria. *Niger Med J*, 2011. 52(1): p. 35-40.
21. Motamedi, M.H., et al., Peripheral and central giant cell granulomas of the jaws: a retrospective study and surgical management. *Gen Dent*, 2010. 58(6): p. e246-51.
22. Metwally, A., A. Draz, and H. Amer, Prevalence Of Reactive Lesions of The Oral Cavity in Educational Hospitals and Institutions in Cairo (Cross Sectional Study). *Egyptian Journal of Histology*, 2024. 47(2): p. 896-903.
23. Alhindi, N.A., et al., A retrospective study of oral and maxillofacial pathology lesions diagnosed at the Faculty of Dentistry, King Abdulaziz University. *Clin Cosmet Investig Dent*, 2019. 11: p. 45-52.
24. Maturana-Ramirez, A., et al., A retrospective analysis of reactive hyperplastic lesions of the oral cavity: study of 1149 cases diagnosed between 2000 and 2011, Chile. *Acta Odontol Latinoam*, 2015. 28(2): p. 103-7.
25. Amirchaghmaghi, M., et al., Survey of reactive hyperplastic lesions of the oral cavity in mashhad, northeast iran. *J Dent Res Dent Clin Dent Prospects*, 2011. 5(4): p. 128-31.
26. Kadeh, H., S. Saravani, and M. Tajik, Reactive hyperplastic lesions of the oral cavity. *Iran J Otorhinolaryngol*, 2015. 27(79): p. 137-44.
27. Guedes, M.M., et al., Oral soft tissue biopsies in Oporto, Portugal: An eight year retrospective analysis. *J Clin Exp Dent*, 2015. 7(5): p. e640-8.
28. Nair, B.M., S.M. Basavaraju, and B. Pachipulusu, Reactive Hyperplastic Lesions of Oral Cavity: A Review of Literature. *J Health Sci Res*, 2019. 10(2): p. 42-6.
29. Hunasgi, S., et al., Assessment of reactive gingival lesions of oral cavity: A histopathological study. *J Oral Maxillofac Pathol*, 2017. 21(1): p. 180.
30. Shadman, N., et al., Peripheral giant cell granuloma: a review of 123 cases. *Dent Res J (Isfahan)*, 2009. 6(1): p. 47-50.
31. Wu, Y.H., et al., Peripheral giant cell granuloma - Case report. *J Dent Sci*, 2022. 17(3): p. 1434-1436.
32. Gandhi, D.B., et al., Reactive Lesions Of Oral Cavity: Reactive Lesions Of Oral Cavity. *National Journal of Integrated Research in Medicine*, 2018. 7(4): p. 154-157.
33. Kalele, K., V. Kanakdande, and K. Patil, Peripheral giant cell granuloma: A comprehensive review of an ambiguous lesion. *Journal of the International Clinical Dental Research Organization*, 2014. 6: p. 118.
34. Fligelstone, S. and D. Ashworth, Peripheral giant cell granuloma: a case series and brief review. *Ann R Coll Surg Engl*, 2024. 106(7): p. 649-651.
35. Montazer Lotf-Elahi, M.-S., G. Farzinnia, and Z. Jaafari-Ashkavandi, Clinicopathological study of 1000 biopsied gingival lesions among dental outpatients: a 22-year retrospective study. *BMC Oral Health*, 2022. 22(1): p. 154.
36. Kamath, K.P., M. Vidya, and P.S. Anand, Biopsied lesions of the gingiva in a southern Indian population - a retrospective study. *Oral Health Prev Dent*, 2013. 11(1): p. 71-9.
37. Manjunatha, B.S., et al., Analysis of gingival biopsies in the Gujarati population: a retrospective study. *Journal of cancer research and therapeutics*, 2014. 10(4): p. 1088-1092.
38. Lakkam, B.D., et al., Relative frequency of oral focal reactive overgrowths: An institutional retrospective study. *J Oral Maxillofac Pathol*, 2020. 24(1): p. 76-80.
39. Babu, B. and K. Hallikeri, Reactive lesions of oral cavity: A retrospective study of 659 cases. *J Indian Soc Periodontol*, 2017. 21(4): p. 258-263.
40. Dovigi, E.A., et al., A retrospective study of 51,781 adult oral and maxillofacial biopsies. *J Am Dent Assoc*, 2016. 147(3): p. 170-6.
41. Lawoyin, J.O., J.T. Arotiba, and O.O. Dosumu, Oral pyogenic granuloma: a review of 38 cases from Ibadan, Nigeria. *Br J Oral Maxillofac Surg*, 1997. 35(3): p. 185-9.
42. Reddy, V., et al., Reactive hyperplastic lesions of the oral cavity: A ten year observational study on North Indian Population. *J Clin Exp Dent*, 2012. 4(3): p. e136-40.
43. Mishra, A. and R.K. Pandey, Fibro-epithelial polyps in children: A report of two cases with a literature review. *Intractable Rare Dis Res*, 2016. 5(2): p. 129-32.
44. Kashyap, B., P.S. Reddy, and P. Nalini, Reactive lesions of oral cavity: A survey of 100 cases in Eluru, West Godavari district. *Contemp Clin Dent*, 2012. 3(3): p. 294-7.

45. Vidyanath, S., et al., Reactive hyperplastic lesions of the oral cavity: A survey of 295 cases at a Tertiary Health Institution in Kerala. Journal of oral and maxillofacial pathology : JOMFP, 2015. 19(3): p. 330-334.
46. Sangle, V.A., et al., Reactive hyperplastic lesions of the oral cavity: A retrospective survey study and literature review. Indian J Dent Res, 2018. 29(1): p. 61-66.
47. Zhao, N., et al., A large-cohort study of 2971 cases of epulis: focusing on risk factors associated with recurrence. BMC Oral Health, 2023. 23(1): p. 229.
48. Monteiro, L.S., et al., A comparative analysis of oral and maxillofacial pathology over a 16-year period, in the north of Portugal. Int Dent J, 2017. 67(1): p. 38-45.
49. Al-Rawi, N.H., Localized Reactive Hyperplastic Lesions of the gingiva: A clinico-pathological study of 636 lesions from Iraq. Mustansiria Dental Journal, 2008.
50. Zarei, M.R., G. Chamani, and S. Amanpoor, Reactive hyperplasia of the oral cavity in Kerman province, Iran: a review of 172 cases. Br J Oral Maxillofac Surg, 2007. 45(4): p. 288-92.
51. Kazmi, F., W. Alamgir, and M. Mumtaz, DIAGNOSTIC CHALLENGES IN ASSESSMENT OF REACTIVE SOFT TISSUE LESIONS OF ORAL CAVITY. International journal of current research and review, 2015. 7: p. 79-86.
52. Peralles, P.G., et al., Gingival and alveolar hyperplastic reactive lesions: clinicopathological study of 90 cases. Brazilian Journal of Oral Sciences, 2006. 5: p. 1085-1089.
53. Chapple, I.L.C., et al., Periodontal health and gingival diseases and conditions on an intact and a reduced periodontium: Consensus report of workgroup 1 of the 2017 World Workshop on the Classification of Periodontal and Peri-Implant Diseases and Conditions. J Periodontol, 2018. 89 Suppl 1: p. S74-s84.
54. Shafti-Keramat, S., et al., Different heparan sulfate proteoglycans serve as cellular receptors for human papillomaviruses. J Virol, 2003. 77(24): p. 13125-35.
55. Rautava, J. and S. Syrjänen, Biology of human papillomavirus infections in head and neck carcinogenesis. Head Neck Pathol, 2012. 6 Suppl 1(Suppl 1): p. S3-15.

المستخلص

الآفات التضخمية التفاعلية الفموية (ORHLs) هي تضخم غير ورمي يشبه الورم يتطور بشكل متكرر في الغشاء المخاطي للفم بسبب الالتهاب المزمن الناجم عن العديد من التهيجات منخفضة الدرجة. وهي شائعة نسبيًا، ويشبه مظهرها السريري التكاثرات السرطانية. تهدف هذه الدراسة إلى تحديد انتشار وتوزيع الآفات التضخمية التفاعلية الفموية بناءً على تصنيف منظمة الصحة العالمية لأورام الرأس والرقبة (2022) في السكان الليبيين على مدى السنوات العشرين الماضية ومقارنة النتائج بالأدبيات السابقة. في هذه الدراسة الاسترجاعية، تمت مراجعة جميع سجلات الآفات التضخمية التفاعلية الفموية التي تم تشخيصها نسيجيًا بين عامي 2002 و 2023 والتي تم جمعها من مستشفى جامعة طرابلس ومركز سراي سلام في طرابلس، ليبيا. تم استخراج المعلومات المتعلقة بالمرء عند التشخيص والجنس وموقع الإصابة والتشخيص النسيجي المرضي وتحليلها باستخدام برنامج SPSS الإحصائي (V.26) باستخدام اختبار مربع كاي. شكلت أورام اللثة المحيطة بالسن 14.5% من إجمالي الحالات التي تم تشخيصها (3210/335) في الخزعات المسجلة للفم والوجه والفكين. كان الورم الحبيبي القبيحي (PG) هو النوع الأكثر شيوعًا من أورام اللثة المحيطة بالسن (48%) يليه الورم الليفي المهيج (30%) (IF) والورم الحبيبي الخلوي العملاق المحيطي (8%) (PGCG) كان ذروة حدوث أورام اللثة المحيطة بالسن في العقد الثالث والرابع (37.6% و 32.8% بآثر رجعي)، مع عمر إجمالي عند بداية التشخيص (متوسط \pm انحراف معياري 7 ± 36.4). كانت العلاقة بين الفئات العمرية وأورام اللثة المحيطة بالسن ذات دلالة إحصائية (P=0.03). وُجدت هيمنة الإناث في جميع الآفات بنسبة (2:1). كانت اللثة هي الموقع التشريحي الأكثر انتشارًا لأورام اللثة المحيطة بالسن، حيث مثلت 31% من الحالات. كانت هناك بعض أوجه التشابه والتناقض بين نتائجنا والدراسات السابقة التي شملت مجموعات سكانية مختلفة. لقد وجدنا اختلافًا جغرافيًا واضحًا في معدل الإصابة النسبي للآفات التفاعلية الفموية في كل محافظة ليبية. يمكن تقييم حدوث آفات الفم التفاعلية الفموية في دول مختلفة بآثر رجعي لتحسين المعرفة بآفات الفم التفاعلية الفموية، وهو أمر بالغ الأهمية لعلماء الأمراض وجراحي الفم والوجه والفكين.