

Prosthetic Rehabilitation for Edentulous Patient with an Acquired Palatal Defect: A Case Report

Muaiyed Mahmoud Buzayan¹,
Norsiah Binti Yunus²,
Siti Mazlipah Binti Ismail³ and
Safa Salim Elhadiry⁴

Abstract

The rehabilitation of a patient with partial resection of soft palate is a challenge. Surgical management is considered one of the preferred treatment options for such cases. However, this is not possible in several clinical situations, for such situations the prosthetic management would be a valuable alternative. This clinical report describes the rehabilitation of an acquired palatal defect with palatal prosthesis to restore the physical separation between the nasopharynx and oropharynx.

Keywords: Obturator; Speech aid; Velopharyngeal incompetence; Velopharyngeal insufficiency; Palatal lift prosthesis; Pharyngeal obturator; Acquired palatal defects

Received: September 09, 2016; **Accepted:** October 26, 2016; **Published:** October 28, 2016

Introduction

The velopharyngeal closure mechanism is responsible for the sound energy and air pressure transmission in both the oral cavity and the nasal cavity. However, as soon as this mechanism is compromised, the nasopharyngeal valve does not entirely close. The soft palate abnormalities can occur in various ways, the resultant defects can be categorized into congenital, developmental or acquired defects according to the causative factor [1,2]. However, soft palate defects can furthermore be classified according to the anatomy and physiology of the involved structures. The diagnosis utilizing this classification may conclude the course of management and treatment. In this classification; the term velopharyngeal insufficiency applies when some or all the soft palate anatomical structure is lacking [2]. While the term velopharyngeal incompetence applies when the soft palate is of adequate dimensions but lacks function for the reason that disease or trauma affecting the muscular. On the other hand, the term velopharyngeal inadequacy describes both incompetence and insufficiency [2].

The soft palate defects may lead to insufficient structure, what affects the functionality of the residual muscles and structures, leading to impairment of the closure with the pharynx. In such cases, pharyngeal obturator prosthesis "speech aid prosthesis" is fabricated to obturate and close the opening between the residual palate and the pharynx. These prostheses create a physical separation between the nasopharynx and oropharynx by extending beyond the residual soft palate. It provides a structure

with which the passavant's pad can produce velopharyngeal closure [1,3].

However, to manage velopharyngeal incompetence in cases of soft palate reduced activity another type of prosthesis is needed. Gibbons and Bloomer [4] described the use of Palatal Lift Prosthesis for the patient with soft palate paralysis. They could improve the elevation of the soft palate, speech clearness, and reduction in the velopharyngeal space [4-6].

This clinical report describes the rehabilitation of an acquired palatal defect with palatal prosthesis and restoring the physical separation between the nasopharynx and oropharynx.

- 1 Department of Prosthodontic Dentistry, Faculty of Dentistry, University of Tripoli, Tripoli, Libya
- 2 Department of Prosthetic Dentistry, Faculty of Dentistry, University of Malaya, Kuala Lumpur, Malaysia
- 3 Department of Oro-maxillofacial Surgical and Medical Sciences, Faculty of Dentistry, University of Malaya, Kuala Lumpur, Malaysia
- 4 Department of Prosthodontics, Faculty of Dentistry, University of Tripoli, Tripoli, Libya

Corresponding author:

Muaiyed Mahmoud Buzayan

✉ muaiyed_zyan@hotmail.com

Department of Prosthodontic Dentistry,
Faculty of Dentistry, University of Tripoli,
Tripoli, Libya.

Tel: +00218924729577

Citation: Buzayan MM, Yunus NB, Ismail SMB, et al. Prosthetic Rehabilitation for Edentulous Patient with an Acquired Palatal Defect: A Case Report. *Periodontics and Prosthodontics*. 2016, 2:3.

Case Report

A 59 years old woman was referred to Prosthetic Department. She complained of very loose upper and lower complete dentures accompanied with speech problems, specifically pronunciation of the B and P letters. The patient had a history of nasopharyngeal carcinoma in 1999 and it was managed with radiotherapy. In 2007, local recurrence was detected. In 2008, she was admitted for nasopharyngectomy via mid-facial de-gloving approach. Intraoral examination showed an acquired defect affecting the left posterolateral region of the soft palate. A new definitive mandibular complete denture and maxillary combined pharyngeal-obturator/ palatal-left prosthesis were fabricated.

Procedure

1- A preliminary impressions were made with irreversible hydrocolloid impression material (Kromopan, Lascod, Illinois, USA). Impression compound (Impression compound; Havard, Berlin, Germany) was used to modify and extend the maxillary stock tray posteriorly (**Figures 1 and 2**).

2- Extensions of the custom trays were checked intra-orally and border molding of the edentulous area was done with low fusing compound (Impression compound Type I, Sds Kerr, USA). The soft palate was recorded initially, in a superiorly displaced position using impression compound (Impression compound; Havard, Berlin, Germany). The secondary impression was then made using addition polysilicone (Gc Exaflex regular, GC America, Alsip, USA) and master cast was poured (**Figure 3**).

3- In order to provide stable occlusion rims to record the Maxillomandibular relationship, upper and lower permanent denture bases were constructed with light cured resin (Eclipse®, Dentsply, USA). A metal loop was incorporated into the upper denture base to provide the retentive mean for the pharyngeal obturator.

4- After obtaining the maxillomandibular records with permanent record bases and occlusion rims, the casts were transferred to a semi adjustable articulator (Protar evo 7, Kavo, Illinois, USA). Denture teeth were arranged on the record bases and a lingualized occlusal schema was achieved. The trial arrangement was checked intraorally to evaluate the centric relation, occlusal vertical dimension and aesthetics (**Figure 4**).

5- To record the defect area functionally, high fusing modelling compound (Impression compound; Havard, Berlin, Germany) was added to the retentive loop posteriorly and inserted into the defect area, while doing that, the patient was asked to flex the neck fully to get contact of the chin to the chest, in order to establish contact of the posterior aspect of the pharyngeal obturator with the tissue covering the anterior tubercle of the atlas. The lateral aspects were formed by rotation and flexion of the neck to achieve chin contact with the left and right shoulders. The patient was asked also to swallow. The obturator seal was checked by confirming that; no liquid escape when asking patient to drink warm water, articulating the plosive sounds such as B and P, and yet the patient still be able to form the nasal consonants m, n, and ng.



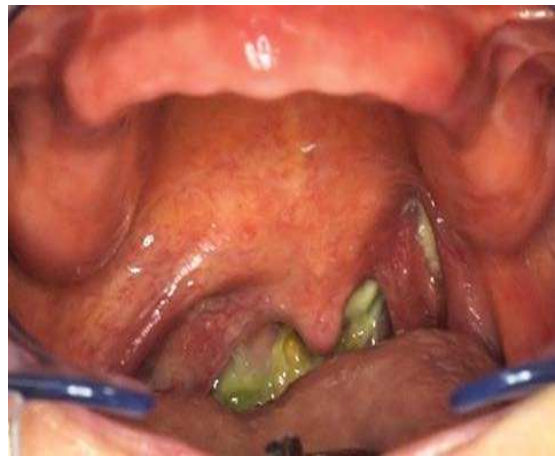

Figure 1 Maxillary arch (blue arrow; the acquired defect).

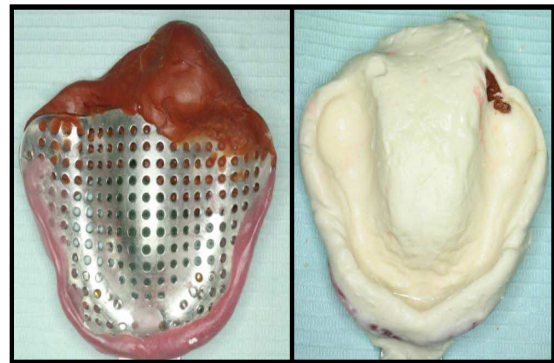

Figure 2 Preliminary impression for maxillary arch.

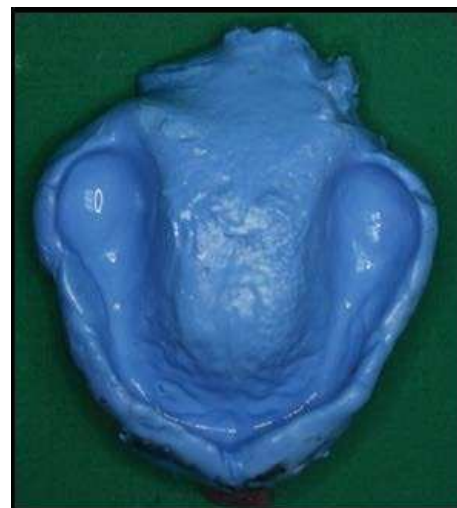

Figure 3 Secondary impression for maxillary arch.

6- After confirming the proper moulding of the impression compound, the compound surface was scraped, and Visco-gel (®) tissue conditioner was applied. Subsequently the upper prosthesis was inserted again. The patient was asked to perform the neck flexing, swallowing and specific letter pronunciation once again, until complete set of the Visco-gel material (**Figure 5**).

7- The defect area impression was poured using altered cast technique, and the pharyngeal obturator wax-up was done. Heat cured acrylic resin (Impact, DEL, UK), was used at the packing stage. After processing the maxillary and mandibular dentures, they were remounted to recheck the occlusion and achieve balanced occlusion and articulation.

At insertion stage, using silicone fit checking material (Fit checker II, GC America, Alsip, USA) palatal extension was checked and adjusted accordingly (Figures 6 and 7). Speech was tested and clarity of pronunciation was confirmed. Retention and stability of the dentures were also checked. Occlusion in centric and eccentric movements was verified using articulating paper and adjusted accordingly. Denture hygiene instructions were given to patients.

Discussion

Patient's speech problem was the result of reduction or absence of pharyngeal wall activity (Velopharyngeal inadequacy) [2]. As this patient refused to subject to any further surgeries, the only option to manage such case was the prosthetic management. The objectives of prosthetic management were to improve speech intelligibility and to prevent food and fluid regurgitation.

In the present clinical case, the patient has a velopharyngeal inadequacy. The one of the complaints of the patient was that she cannot pronounce some alphabets, specifically B and P "the plosive letters". These letters needs the oral cavity to be closed chamber, [2] in this patient the velopharyngeal inadequacy led to hyper-nasality and the inability to pronounce these plosive



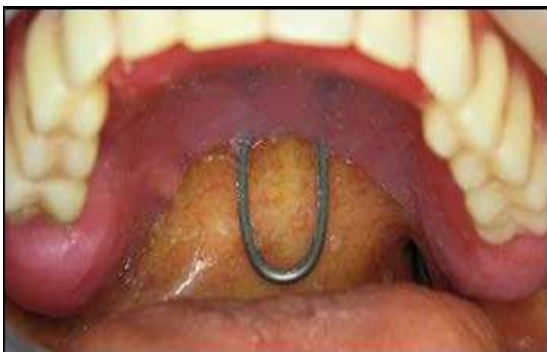

Figure 4 The upper trial denture in place.

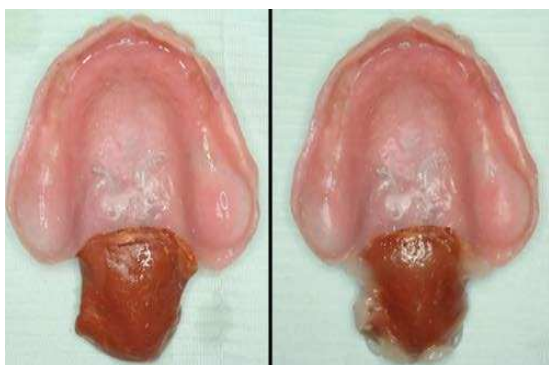

Figure 5 Impression of the defect area using impression compound (left) tissue conditioner application and moulding (right).



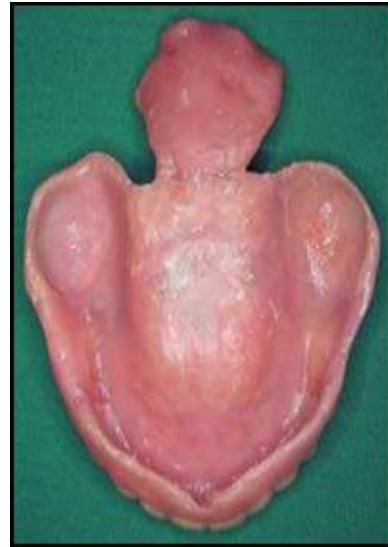

Figure 6 Processed and finished upper prosthesis.



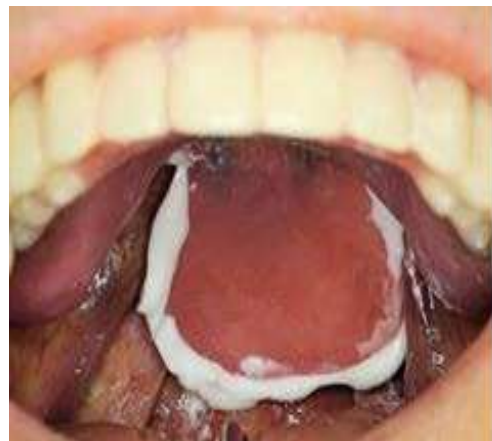

Figure 7 Prosthesis in position with pressure indicator silicone material.

letters. She had unilateral soft palate defect, which considered more difficult to be managed than the bilateral defect, as the configuration of the residual soft palate may complicate the prosthesis situation [1,2]. A conventional acrylic complete denture was fabricated for the upper arch, with pharyngeal obturator on the left side and palatal lift on the right side of the extension.

The patient after receiving the speech aid prosthesis, she was capable to pronouintiate the plosive letters properly, while she still can pronounce M, N and NG "nasal consonants". The swallowing and deglutition were also examined, and the patient was satisfied with the results.

Conclusions

The prosthetic management could be a valuable alternative to the surgical option in cases with palatal defect. In this case report, palatal lift prosthesis was efficient in improving the soft palate function of a patient with velopharyngeal inadequacy. However, different patients with varied palatal defects need to be treated individually and accordingly.

References

- 1 Beumer J, Curtis TA, Marunick MT (1996) Maxillofacial rehabilitation: Prosthesis and surgical consideration. 1st edn. St Louis Ishiyaku Euro America Inc., USA.
- 2 Eckert SE, Desjardins RP, Taylor TD (2000) Clinical management of the soft palate defect. In: Taylor TD (ed.), Clinical maxillofacial prosthetics. Quintessence Publishing Company, Chicago, USA, pp: 121-132.
- 3 Glaser ER, Skolnick ML, McWilliams BJ, Shprintzen RJ (1979) The dynamics of Passavant's ridge in subjects with and without velopharyngeal insufficiency-a multi-view video fluoroscopic study. Cleft Palate J 16: 24-33.
- 4 Gibbons P, Bloomer H (1958) A supportive-type prosthetic speech aid. J Prosthet Dent 8: 363-369.
- 5 Schaefer KS, Taylor TD (2000) Clinical application of the palatal lift. In: Taylor TD (ed.), Clinical maxillofacial prosthetics. Quintessence Publishing Company, Chicago, USA, pp: 133-143.
- 6 Gonzales JB, Aronson AE (1970) Palatal lift prosthesis for treatment of anatomic and neurologic palatopharyngeal insufficiency. Cleft Palate 7: 91-103.